Management of Tyndall Effect



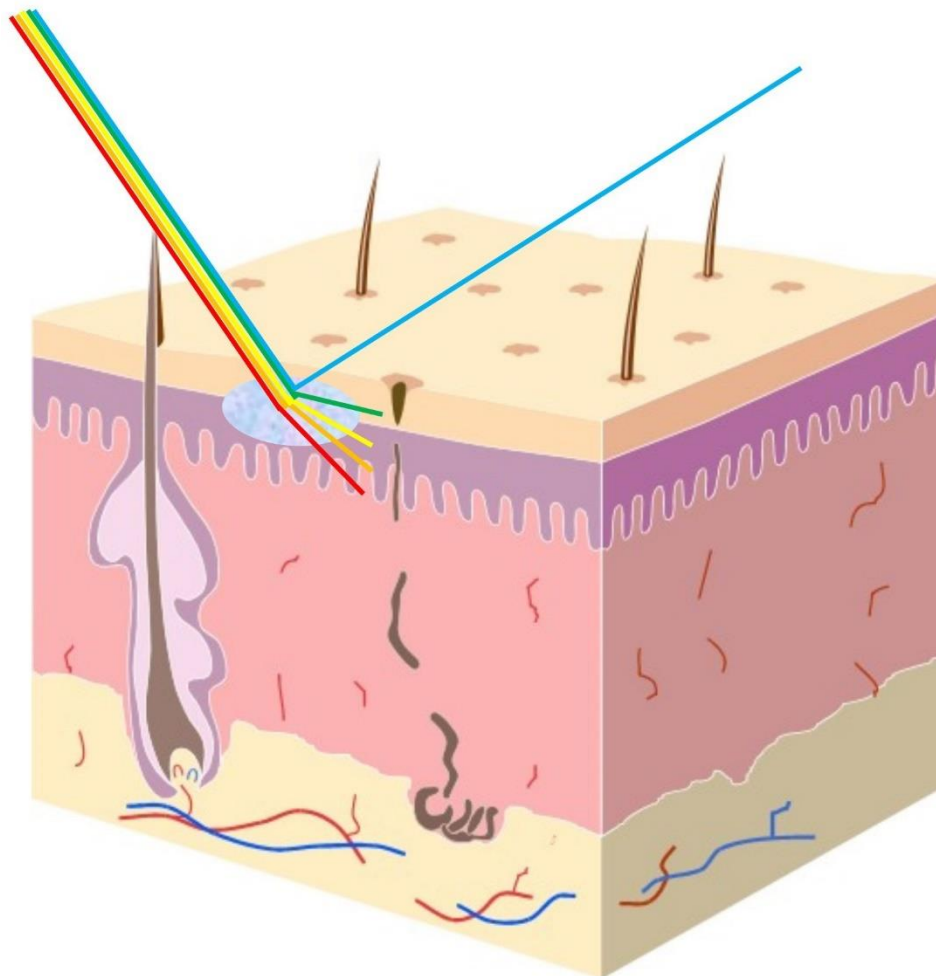

Seriousness of complication		Frequency of complication	
Moderate complication	x	Infrequent	x
Title	Management of Tyndall Effect		
Author	Dr Martyn King		
Date	July 2018		
Version	2.2		

Management of Tyndall Effect

Definition:

The Tyndall effect is named after the Irish Physicist, John Tyndall (1820-1893), who first described the feature.

“The phenomenon in which light is scattered by particles of matter in its path. It enables a beam of light to become visible by illuminating dust particles, etc.”¹

Introduction:

In aesthetics, the Tyndall effect is used to describe the bluish hue that is visible within the skin caused by too superficial placement of hyaluronic acid (HA) filler². The Tyndall effect is more commonly referred to as Rayleigh scattering by physicists after Lord Rayleigh who studied the process in more detail. The principle of the Tyndall effect is that different wavelengths of light do or do not scatter depending on the size of the substance they encounter³. Blue light is scattered about 10 times more than red light when passing through very small particles. It is for this reason that the sky appears blue and that a pool of hyaluronic acid beneath the skin scatters more light of shorter wavelength and has a bluish discolouration. A greater amount of small particles within a substance, the greater the scattering and the more obvious discolouration. This is the reason the Tyndall effect is more common with more particulate dermal fillers.

Incidence:

Some articles refer to this complication occurring commonly and others infrequently. No large studies reported any data on the incidence of the Tyndall

effect. However it does seem to be dependent to a large degree on the skill of the injector, the injection technique, the area treated and the product used so it is likely the incidence will vary quite widely between different practitioners.

Signs and symptoms:

The Tyndall effect can be caused if HA is placed too superficially or in large boluses and may be mistaken for a mild but deep bruise² (although it does not resolve over a few days unlike bruising). Often the area is slightly raised or lumpy due to the superficial placement of the filler. The discolouration may be very mild and difficult to see in poor lighting. The Tyndall effect can be distressing for patients and gives a poor aesthetic outcome leading to anxiety and dissatisfaction⁴. The Tyndall effect may be visible immediately after treatment although it may appear after a few days and, without corrective measures, may last for months or years⁵.



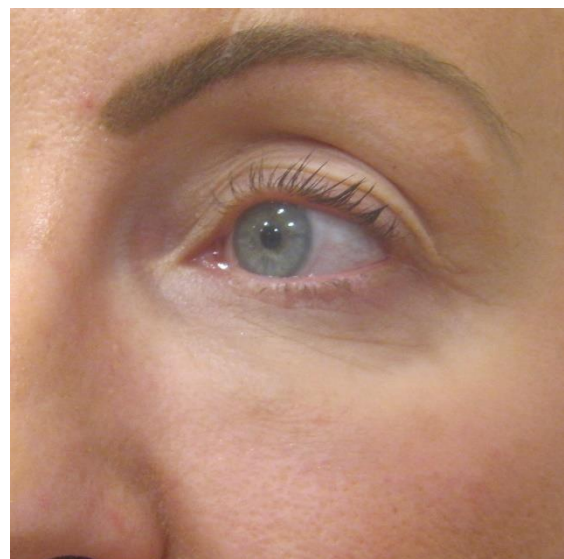

Areas of caution:

The Tyndall effect is more likely to occur where there is thinning of the skin⁶ whether this is due to the area being treated, due to the general skin condition or the age of the patient. The tear trough and perioral or smoker's lines⁷ are more common sites to observe this complication, however there are many instances that have been reported in the nasolabial folds which is more likely due to incorrect product placement by an inexperienced practitioner.

Minimising the risk:

Specific discussion regarding the risk of developing a Tyndall effect following treatment should be part of the consent process when using HA fillers, particularly when injecting into an area of caution. Assess the patient's skin for thickness and develop a treatment plan accordingly. Avoid treating high risk areas if the skin is already thin and compromised.

Correct technique is the fundamental way to prevent this complication occurring⁴. Depth of injection is paramount to prevent Tyndall's effect, for example, in the tear trough region the filler should be placed at the periosteal level or at least in the sub-orbicularis plane⁶. Similarly, as we know that light refraction will be far more significant in a relatively large pool of hyaluronic acid compared to a small one, injecting only very small aliquots and avoiding larger bolus deposition in areas of caution and when injecting more superficially will help to alleviate the risk further.

Certain products claim to have company data to support the reduction of Tyndall effect due to their molecular structure, the use of cross linked with non-cross linked

HA in combination with the addition of amino acids and minerals. There is a general consensus within the evidence that particulate dermal fillers with larger particle size are more likely to result in the Tyndall effect when injected incorrectly⁵ and particularly non-animal stabilised hyaluronic acid (NASHA) gel⁸.

Treatment of Tyndall Effect:

Firm massage may be sufficient to flatten and disperse excessive, superficial or a poor aesthetic result of hyaluronic acid filler^{4, 9}. Massage is most likely to be successful as soon as the effect is noticed and ideally at the time of treatment, the longer the delay, the less likely this is to be successful and certainly after more than a few days, it is unlikely to resolve the problem.

A simple stab excision using an 18G needle and simply expressing the filler from the area may be successful⁶. Aspiration⁹ using a needle and syringe may remove the filler material in some cases or more formal incision and drainage⁴ may be required. Alternatively, a small 1-2mm incision can be made in the centre of the area of Tyndall effect using a number 11 surgical blade and the superficial filler can be squeezed out using two opposing cotton swabs at either end of the area of discolouration¹⁰.

The mainstay of treatment for Tyndall's effect is to dissolve the hyaluronic acid using Hyaluronidase^{2, 4, 5, 6, 7, 9, 11} (See Aesthetic Complications Expert Group guidance on The Use of Hyaluronidase in Aesthetic Practice). This will often lead to complete resolution of the problem within 24 hours although occasionally a second treatment with Hyaluronidase may be required¹¹. Dosage will vary according to the amount of hyaluronic acid present in

the area and whether the patient requests the filler to be completely removed or just the area of concern. Typical dosages reported in the literature were between 30 and 75 units. Hyaluronidase may be used at any time and has even been shown to be effective 63 months after initial injection of HA¹².

There is a limited amount of evidence to support the use of Q-Switched Nd:YAG 1064 nm to help to reduce Tyndall effect^{3, 13}. The mechanism of action is unclear and no discrete chromophore has been identified using spectrophotometric analysis of the filler material. More evidence would be needed before this technique could be recommended by the expert group.

Finally camouflage make-up can be used to cover the discolouration if the patient is not keen to have any other intervention.

Follow-up

All patients presenting with Tyndall's effect should be carefully followed-up and photographs should be taken to objectively assess over time. If the practitioner is unable or has been unsuccessful in dealing with the complication, it is recommended to make an onward referral to a practitioner who has more experience in this area.

Good follow up and support, a full explanation to the patient and appropriate consent is the best approach to stop a complication turning into a medical malpractice claim!

References

1. Collins English Dictionary - Complete & Unabridged 10th Edition 2009 © William Collins Sons & Co. Ltd. 1979, 1986.
2. DeLorenzi C. Complications of injectable fillers. *Aesthet Surg J* 2013;33:561-75
3. Hirsch RJ, Narurkar V, Carruthers J. Management of injected hyaluronic acid induced Tyndall effect. *Lasers Surg Med* 2006;38(3):202-4
4. Cohen JL. Understanding, Avoiding, and Managing Dermal Filler Complications. *Dermatol Surg* 2008;34 Suppl 1:92-9
5. Sundaram H. Curing the Blues: Resolution of the Tyndall Effect Through Removal of a Misplaced NASHA Filler with Hyaluronidase. *Practical Derm* 2009:28-30
6. Niamtu J III. Complications in Fillers and Botox. *Oral Maxillofac Surg Clin North Am* 2009;21(1):13-21
7. Nettar K, Maas C. Facial Filler and Neurotoxin Complications. *Facial Plast Surg* 2012;28(3):288-93
8. Finn JC, Cox S. Fillers in the periorbital complex. *Facial Plast Surg Clin North Am* 2007;15(1):123-32
9. Sclafani AP, Fagien S. Treatment of Injectable Soft Tissue Filler Complications. *Dermatol Surg* 2009;35:1672-80
10. Douse-Dean T, Jacob CI. Fast and easy treatment for reduction of the Tyndall effect secondary to cosmetic use of hyaluronic acid. *J Drugs Dermatol*. 2008 Mar;7(3):281-3.
11. Brody H. Use of Hyaluronidase in the Treatment of Granulomatous Hyaluronic Acid Reactions or Unwanted Hyaluronic Acid Misplacement. *Dermatol Surg* 2005;31:893-7
12. Soparka CNS, Patrinely JR, Tschen J. Erasing Restylane. *Ophthal Plast Reconstr Surg Vol* 2004;20(4):317-8
13. Cho SB, Lee SJ, Kang JM, Kim YK, Ryu DJ, Lee JH. Effective treatment of a injected hyaluronic acid-induced Tyndall effect with a 1064-nm Q-switched Nd:YAG laser. *Clin Exp Dermatol* 2009;34(5):637-8

Management of Tyndall Effect

The ACE Group have produced a series of evidence based and peer reviewed guidelines to help practitioners prevent and manage complications that can occur in aesthetic practice. These guidelines are not intended to replace clinical judgement and it is important the practitioner makes the correct diagnosis and works within their scope of competency. Some complications may require prescription medicines to help in their management and if the practitioner is not familiar with the medication, the patient should be appropriately referred. Informing the patient's General Practitioner is considered good medical practice and patient consent should be sought. It may be appropriate to involve the General Practitioner or other Specialist for shared care management when the treating practitioner is not able or lacks experience to manage the complication themselves. Practitioners have a duty of care and are accountable to their professional bodies and must act honestly, ethically and professionally.

Author

Dr Martyn King

Expert Group

Dr Martyn King (Chair)

Emma Davies RN NIP (Vice Chair)

Dr Cormac Convery

Sharon King RN NIP

Dr Lee Walker

Consensus Group

Dr Ben Coyle

Dr Ravi Jain

Dr Harryono Judodihardjo

Dr Sam Robson

Helena Collier RN NIP

Andrew Rankin RN NIP